**Publication History:** 

Received: July 23, 2017

Keywords:

Accepted: December 27, 2017

Published: December 29, 2017

Multiple Sclerosis, Corpus

Callosum, Bedside Test

**Case Report** 

# Multiple Sclerosis, Corpus Callosum and Bedside Test

# Khin Maung Bo

Hull & York Medical School, John Hughlings Jackson Building, University of York, Heslington, York YO10 5DD, UK

# Abstract

**Background:** The main feature of Multiple Sclerosis (MS) is demyelination which slows down the conduction of Axons in the Central Nervous System. All the signs and symptoms of MS are result of this feature. Corpus Callosum (CC) is one of the biggest myelinated structure in the brain and often involved in the demyelination process.

**Objectives:** (1) To develop a bedside test that reflects CC involvement in MS and test it on MS patients (2) To determine prevalence of positive CC bedside test in MS sufferers

**Methods:** Clapping with alternative supination/pronation needs synchronisation of both hemispheres through CC. This will be used as a bedside test reflecting integrity of CC. The speed of clapping is compared with the speed of single hand shakings. 70 consecutive patients, suffering from MS, were seen in clinics and home visits starting from 01 09 2016. Exclusion criteria were Upper limb strength <3/5 MRC scale, Impaired position sense in the upper limbs, Pain including neuropathic sensation, visual impairment, Stroke, Cognitive impairment, intentional tremor, musculo-skeletal conditions affecting hand movement disorder involving upper limb(s).

**Results:** Out of 70 patients, 31 patients were excluded, 34 patients showed no difference in the speed between the clapping and single hand shaking and 3 patients showed noticeable difference between the clapping and single hand shakings. Comparison of CC thickness on MRI scan between three **positive** patients and three negative matched patients clearly showed marked thinning of CC in the three positive patients.

**Conclusions:** The study showed at 4.2% of the patients showed dyssynchronisation of the hand movements (clapping) all of whom showed marked thinning on MRI scans.

# Introduction

Corpus Callosum (CC) is the structure that connects both hemisphere in both directions. If there is deficiency in the connection, there will be dyssynchronisation in bimanual and bipedal activities. There is a bedside sensory test for CC developed by Kazuo Satomi [1,2]. Sensory tests are not generally applicable in MS as many of the MS sufferers have variety of sensory impairments. Motor bedside test would be more appropriate and the author has designed the motor test for upper limbs.

### **Material & Methods**

- 1. Bedside Test It involves the speed of clapping compared with the speed of supination/pronation shaking of each hand separately (Figure 1).
- 2. 70 consecutive MS Patients (Table 1) seen by the author during clinic and home visits were subjected to the CC motor bedside test after excluding the following:
- 3. Impaired coordination
- 4. Impaired vision
- 5. Severe cognitive problem that could not follow instruction
- 6. Painful upper limb (including neuropathic pain)
- 7. Impaired position sense
- 8. Involuntary movements involving upper limb(s)
- 9. Stroke
- 10. Muscle weakness of upper limbs (<3/5 MRC scale)
- 11. Musculo-skeletal conditions affecting upper limbs

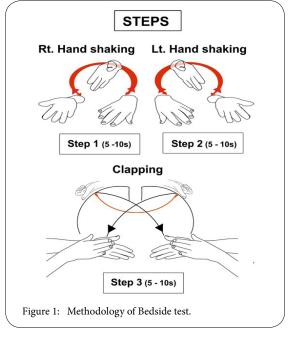

**Corresponding Author:** Dr. Khin Maung Bo, Hull & York Medical School, John Hughlings Jackson Building, University of York, Heslington, York YO10 5DD, United Kingdom; E mail: khinmaung.bo@nhs.net

Citation: Bo KM (2017) Multiple Sclerosis, Corpus Callosum and Bedside Test. Int J Neuro Disord Interv 1: 110. doi: https://doi.org/10.15344/ijndi/2017/110

 $\label{eq:copyright: © 2017 Bo. This is an open-access article distributed under the terms of the Creative Commons Attribution License, which permits unrestricted use, distribution, and reproduction in any medium, provided the original author and source are credited.$ 

Citation: Bo KM (2017) Multiple Sclerosis, Corpus Callosum and Bedside Test. Int J Neuro Disord Interv 1: 110. doi: https://doi.org/10.15344/ijndi/2017/110

#### Page 2 of 4

#### 31 (44%) patients were excluded:

12(17%) patients for weakness, 9(12%) patients for ataxia, 2(3%) patients for impaired vision, 5(7%) patients for cognitive impairment, 2(3%) patients for stroke, 1 (1.5%) patient for Pain [3,4].

# Findings

3 (4.2%) patients showed noticeable slowing of speed of clapping and two patients finding were questionable due to functional overlay, 34 (48%) patients showed no noticeable difference in the speed of hand shakings and clapping. It is difficult to determine in 2 patients (3%) due to functional overlay.

MRI images of the three positive patients were then reviewed. Thinnest segments of their CC were measured (Figure 2). The three positive patients were then matched with three negative patients from the sample (age & duration of MS) for comparison. The average thickness of CC in positive patients is 2.1mm and for the three matched negative patients is 3.6mm (Table 2). The finding support that there is correlation between thickness of CC and dys-synchrony between the two sides [5].

# **Representativeness of the Sample**

Sample Frame was taken from filing cabinets. There were 367 MS patients under our team caseload which covers North Lincolnshire

and Northeast Lincolnshire in UK (Total population 329420 in 2015). There are two outliers (Age 18 & 87) in the Sample Frame and they are excluded to match the Sample. Sample Frame is now 365. Mean age of Sample Frame is 55.56 as shown in the Age Distribution Graph. Maximum Prevalence is between 50 to 59 years. Female to Male ratio of Sample Frame is 2.04 [6,7].

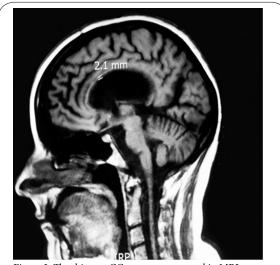

Figure 2: The thinnest CC segment measured in MRI scan.

No. 1.	Name J A	Age 45	Sex F	Exclusion criteria	No. 36.	Name K J	Age 57	Sex M	Exclusion criteria
2.	Dl	52	F		37.	SÍ	67	F	
3.	LB	61	F		38.	VK	58	F	weakness
4.	DB	55	M	weakness	39.	S K	67	F	Low cognitive
5.	S B	68	F		40.	ΡL	60	F	ataxia
6.	M B	51	М	weakness	41.	ΚL	56	М	
7.	J B	73	F	Low cognitive	42.	ΤL	60	М	weakness
8.	A B	57	F	0	43.	ΜL	40	F	ataxia
9.	N B	61	F	Low cognitive	44.	SL	50	F	
10.	CB	59	F	Low cognitive	45.	GМ	41	М	ataxia
11.	AC	48	F	U	46.	LΜ	49	F	
12.	JC	55	F		47.	S M	51	F	ataxia
13.	ĴC	53	F		48.	JМ	48	М	impaired vison
14.	M	74	М		49.	ΕM	9	F	ataxia
15.	R C	32	F		50.	SO	57	F	
16.	D	66	М		51.	GΟ	59	М	
17.	CF	67	М	ataxia	52.	ΚO	54	М	stroke
18.	A F	54	F		53.	B P	61	F	
19.	ΕF	60	F	weakness	54.	DP	55	F	Impaired vision
20.	M F	51	F		55.	G P	65	М	
21.	WF	47	F		56.	DP	57	F	weakness
22.	JG	45	F		57.	D R	73	М	
23.	MG	64	F	weakness	58.	S P	46	М	
24.	GG	65	F	weakness	59.	S R	56	F	ataxia
25.	CG	64	F		60.	P S	20	М	
26.	S G	66	F	weakness	61.	A S	56	F	stroke
27.	A G	49	F	weakness	62.	LS	60	F	ataxia
28.	KG	36	F		63.	B S	68	F	pain
29.	SH	56	М		64.	JS	50	М	
30.	РН	61	F		65.	S T	54	F	ataxia
31.	ΗH	56	F	Low cognitive	66.	ΤТ	64	М	
32.	ΑH	50	F	weakness	67.	R V	34	F	
33.	ΤН	40	М		68.	M W	60	М	
34.	SI	54	F		69.	S W	42	М	
35.	DJ	63	F	weakness	70.	S W	65	F	

Citation: Bo KM (2017) Multiple Sclerosis, Corpus Callosum and Bedside Test. Int J Neuro Disord Interv 1: 110. doi: https://doi.org/10.15344/ijndi/2017/110

Page 2 of 4

#### Three positive patients

- Duration of MS: 8, 10, 10 years (average 9.33 years)
- CC Thickness on MRI Scan<sup>2.1</sup>mm ((2016), 2.1mmm (2008), 2.1mm (2015) average thickness 2.1mm The three matched patients
- Duration of MS: 10, 10, 7 (average 9 years)
- CC thickness on MRI scan: 3.9mm (2015), 3.6mm (2016), 3.9mm (2015) average thickness 3.8mm
- Table 2: The average thickness of Corpus Callosum.

In the sample, Female to Male ratio is 2.18. Age range is from 20 to 74 with the mean age of 55.5. Maximum prevalence is between 50 to 59 years

Both Graphs are Negative Skewed as Maximum Prevalence is between 50 to 59 in both Sample and Sample Frame.

Although Sample size is only 19% of Sample Frame, it is found to be representative of the Sample Frame (Figure 3) [8].

#### Extension study

As an extension of the above study, further sampling was taken from clinics and home visits in July, August and September 2017. All the exclusion criteria from the first study still applied. In addition, the patients must not be from the first sample and their MRI scans must be accessible and the measurement of thinnest segment must be greater than 2.5mm (the author have arbitrarily chosen 2.5 mm thickness a cut-off point as the average CC of positive patients from the first study is 2.1mm). MRI scans were reviewed the day before the clinic, and bedside clapping test was performed in clinics or home visits the next day [9,10].

#### Finding of Extension Study

There were 17 MS patients (Table 3) who met the criteria and none of the patients showed dys-synchrony in Bedside Clapping Test .

#### **Conclusion of the Extension Study**

The finding showed that if the CC is thick enough (>2.5mm), synchrony of bimanual activity is intact.

#### Discussion

Dys-synchrony of bimanual activity like clapping reflects dyssynchrony between the two hemispheres which reflects CC deficiency

	Name	Age	Sex	Clinic/HV	CC in mm	MRI	MS duration (years)
1.	ML	45	М	02 07 2017	6.5	2016	3
2.	MS	41	М	03 07 2017	3.9	2013	10
3.	TC	56	F	03 07 2017	5.9	2014	3
4.	VM	75	F	13 07 2017	4.8	2014	10
5.	LD	31	F	13 07 2017	3.0	2017	4
6.	СР	56	F	18 07 2017	2.8	2017	36
7.	WC	68	F	25 07 2017	3.9	2015	6
8.	LR	57	F	31 07 2017	3.9	2016	9
9.	PM	77	F	31 07 2017	3.4	2013	17
10.	ML	45	М	02 08 2017	4.9	2016	2
11.	RA	51	М	02 08 2017	3.4	2015	
12.	SM	54	F	21 08 2017	3.9	2011	
13.	MF	53	М	06 09 2017	2.7	2013	29
14.	VB	62	F	15 09 2017	4.8	2015	3
15.	JS	54	F	22 09 2017	3.6	2014	
16.	JM	44	М	25 09 2017	4.2	2017	
17.	DV	43	М	20 09 2017	4.2	2013	

unless proven otherwise. MRI scan measurements support the correlation between the thinness of CC and dys-syncrony of left and right in bimanual activities. The authoralso has video evidence of howthese positive patients struggled to do clapping despite being strong enough upper limbs (at least 4/5 MRC scale) which has never seen before until the author looked for it. The author has experienced with hundreds of neurological patients with a variety of neurological conditions in the last twenty years. Although MS can have complex

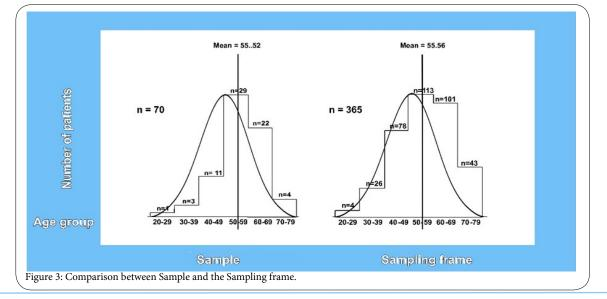

IJNDI, an open access journal Volume 2. 2016. 110

Citation: Bo KM (2017) Multiple Sclerosis, Corpus Callosum and Bedside Test. Int J Neuro Disord Interv 1: 110. doi: https://doi.org/10.15344/ijndi/2017/110

manifestation of signs and symptoms, CC deficiency can cause specific clinical sign (another example of dys-synchrony is observed in Internuclear Opthalmoplegia where the deficiency lies in Medial Longitudinal Fasciculus and this was accepted without Imaging or Neurophysiology evidence) [11].

It will be helpfulif it is possible to measure speed of conduction of CC fibres and viewing CC fibres with Diffusion Tensor Imaging (DTI) [12].

# Conclusion

- There is subset of MS patients who showed dys-syncrony in bimanual activity and all of them showed marked thinning of CC on MRI scans.
- DTI can be useful for further research.
- The significance of this finding especially in Neuro Rehabilitation is still unknown.
- Further larger studies need to verify the findings of this study.

# **Competing Interests**

The author declare no competing interests.

#### Reference

- Barghi A, Allendorfer JB, Taub E, Womble B, Hicks JM, et al. (2018) Phase II Randomized Controlled Trial of Constraint-Induced Movement Therapy in Multiple Sclerosis. Part 2: Effect on White Matter Integrity. Neurorehabil Neural Repair 32: 233-241.
- Tanaka Y, Satomi K (2016) Garcin's Syndrome with Adenoid Cystic Carcinoma. Intern Med 55: 1937-1938.
- Dennis EL, Rashid F, Villalon-Reina J, Prasad G, Faskowitz J (2016) Multimodal Registration Improves Group Discrimination in Pediatric Traumatic Brain Injury. Brainlesion 10154: 32-42.
- 4. Bhatia MS, Saha R, Doval N (2016) Delusional Disorder in a Patient with Corpus Callosum Agenesis. J Clin Diagn Res10: VD01-VD02.
- Kale A, Joshi P, Kelkar AB (2016) Restricted diffusion in the corpus callosum: A neuroradiological marker in hypoxic-ischemic encephalopathy. Indian J Radiol Imaging 26: 487-492.
- Kosugi T, Isoda H, Imai M, Sakahara H (2004) Reversible focal splenial lesion of the corpus callosum on MR images in a patient with malnutrition. Magn Reson Med Sci 3: 211-214.
- de Luis-García R, Westin CF, Alberola-López C (2011) Gaussian mixtures on tensor fields for segmentation: applications to medical imaging.Comput Med Imaging Graph 35: 16-30.
- Sieradzka D, Power RA, Freeman D, Cardno AG, Dudbridge F, et al. (2015) Heritability of Individual Psychotic Experiences Captured by Common Genetic Variants in a Community Sample of Adolescents. Behav Genet 45: 493-502.
- Ahmadvand A, Shahidi SB, Talari H, Ghoreishi FS, Mousavi GA (2017) Morphology of the corpus callosum and schizophrenia: A case-control study in Kashan, Iran. Electron Physician 9: 5478-5486.
- Caligiuri ME, Barone S, Cherubini A, Augimeri A, Chiriaco C (2014) The relationship between regional microstructural abnormalities of the corpus callosum and physical and cognitive disability in relapsing-remitting multiple sclerosis. Neuroimage Clin 7: 28-33.
- Anandh KR, Sujatha CM, Ramakrishnan S (2014) Atrophy analysis of corpus callosum in Alzheimer brain MR images using anisotropic diffusion filtering and level sets. Conf Proc IEEE Eng Med Biol Soc 2014: 1945-1948.
- Ribolsi M, Daskalakis ZJ, Siracusano A, Koch G (2014) Abnormal asymmetry of brain connectivity in schizophrenia. Front Hum Neurosci 8: 1010.

Page 4 of 4